

REPORT DOCUMENTATION PAGE				Form Approved OMB No. 0704-0188	
<p>The public reporting burden for this collection of information is estimated to average 1 hour per response, including the time for reviewing instructions, searching existing data sources, gathering and maintaining the data needed, and completing and reviewing the collection of information. Send comments regarding this burden estimate or any other aspect of this collection of information, including suggestions for reducing the burden, to the Department of Defense, Executive Service Directorate (0704-0188). Respondents should be aware that notwithstanding any other provision of law, no person shall be subject to any penalty for failing to comply with a collection of information if it does not display a currently valid OMB control number.</p> <p><b>PLEASE DO NOT RETURN YOUR FORM TO THE ABOVE ORGANIZATION.</b></p>					
1. REPORT DATE (DD-MM-YYYY) 08/03/2017		2. REPORT TYPE Publication/Journal		3. DATES COVERED (From - To)	
4. TITLE AND SUBTITLE A unique case of muscle-invasive metastatic breast cancer mimicking myositis				5a. CONTRACT NUMBER	
				5b. GRANT NUMBER	
				5c. PROGRAM ELEMENT NUMBER	
6. AUTHOR(S) Capt Janelle Gyorffy				5d. PROJECT NUMBER	
				5e. TASK NUMBER	
				5f. WORK UNIT NUMBER	
7. PERFORMING ORGANIZATION NAME(S) AND ADDRESS(ES) 59th Clinical Research Division 1100 Willford Hall Loop, Bldg 4430 JBSA-Lackland, TX 78236-9908 210-292-7141				8. PERFORMING ORGANIZATION REPORT NUMBER  17306	
9. SPONSORING/MONITORING AGENCY NAME(S) AND ADDRESS(ES) 59th Clinical Research Division 1100 Willford Hall Loop, Bldg 4430 JBSA-Lackland, TX 78236-9908 210-292-7141				10. SPONSOR/MONITOR'S ACRONYM(S)	
				11. SPONSOR/MONITOR'S REPORT NUMBER(S)	
12. DISTRIBUTION/AVAILABILITY STATEMENT Approved for public release. Distribution is unlimited.					
13. SUPPLEMENTARY NOTES					
14. ABSTRACT					
15. SUBJECT TERMS					
16. SECURITY CLASSIFICATION OF:			17. LIMITATION OF ABSTRACT	18. NUMBER OF PAGES	19a. NAME OF RESPONSIBLE PERSON
a. REPORT	b. ABSTRACT	c. THIS PAGE			Clarice Longoria
					19b. TELEPHONE NUMBER (Include area code) 210-292-7141

**Title:** A Unique Case of Muscle-Invasive Metastatic Breast Cancer Mimicking Myositis

**Authors:**

Janelle Gyorffy<sup>1</sup>, Samuel M. Philbrick<sup>1</sup>, Adrian R. Bersabe<sup>2</sup>, Richard J. Upton<sup>3</sup>, Derek A. Mathis<sup>3</sup>, Austin Peters<sup>4</sup>, Alexander Brown<sup>2</sup>

**Affiliations:**

<sup>1</sup>Department of Internal Medicine, SAUSHEC, San Antonio, TX

<sup>2</sup>Department of Hematology Oncology, SAUSHEC, San Antonio, TX

<sup>3</sup>Department of Pathology, SUASHEC, San Antonio, TX

<sup>4</sup>Department of Radiology, SAUSHEC, San Antonio, TX

**Corresponding Author:**

Dr. Janelle Gyorffy

Department of Internal Medicine

3551 Roger Brooke Dr

Fort Sam Houston, TX 78234

Phone: (210) 916-8067

Email: janelle.b.gyorffy.mil@mail.mil

## ***Abstract***

Breast cancer rarely metastasizes to the muscles, and it is even more unusual for this phenomenon to result in airway compromise. We present a unique case of an 84-year-old female who presented with neck swelling and upper airway obstruction due to metastatic breast cancer invading the sternocleidomastoid muscles. After establishing the diagnosis and discussing possible treatment options, the patient elected for anti-estrogen therapy, palliative tracheostomy, radiation therapy, and hospice services.

## ***Introduction***

Breast cancer is the most commonly diagnosed cancer in women. The incidence of breast cancer increases with age, and a woman's lifetime risk is approximately 12.5%. While breast cancer is diagnosed at stage 1 in approximately half of non-Hispanic white women, diagnosis of metastatic disease as the initial presentation is seen in 6% of patients [1]. Breast cancer typically metastasizes to lung, liver, and bone [2]. Involvement of skeletal muscle is rare, but when it occurs, it usually presents with contiguous involvement of a soft-tissue lesion and may appear clinically as a lump or mass. It may also occur in the setting of extensive bone involvement or in the presence of widely disseminated disease [3, 4]. Extranodal head and neck metastases are also uncommon with only a few case reports and case series documenting involvement of the thyroid, mandible, subcutaneous tissues, or pharynx [5- 11]. Thus, metastases to muscles of the neck are almost unheard of, with only one such case documented in medical literature [12]. We report the exceedingly unusual case of an 84 year-old African-American female with neck swelling and airway obstruction due to metastatic breast cancer invading the musculature of the head and neck.

## ***Case Report***

An 84-year-old African American female with no known history of malignancy initially presented at a local Emergency Department (ED) with complaint of dyspnea for several months. Patient was diagnosed with asthma and given an albuterol inhaler. Five months later, she presented to our ED with progressive neck swelling and dysphagia. Urgent evaluation with Otolaryngology (ENT) was arranged as she was noted to have difficulty

controlling her secretions. During ENT evaluation, she acutely developed respiratory failure requiring emergent fiber-optic nasotracheal intubation and transfer to the medical intensive care unit (MICU).

A CT of the neck, chest, abdomen, and pelvis was remarkable for extensive inflammatory stranding of multiple muscular and fascial planes in the neck, mediastinum, and anterior chest. There was also moderate narrowing of the supraglottic airway (Figure 1). There was no evidence of other evidence of distant metastases. The CT did not reveal any bony lesions. A PET-CT and bone scan were unable to be performed given patient's unstable condition in the MICU.



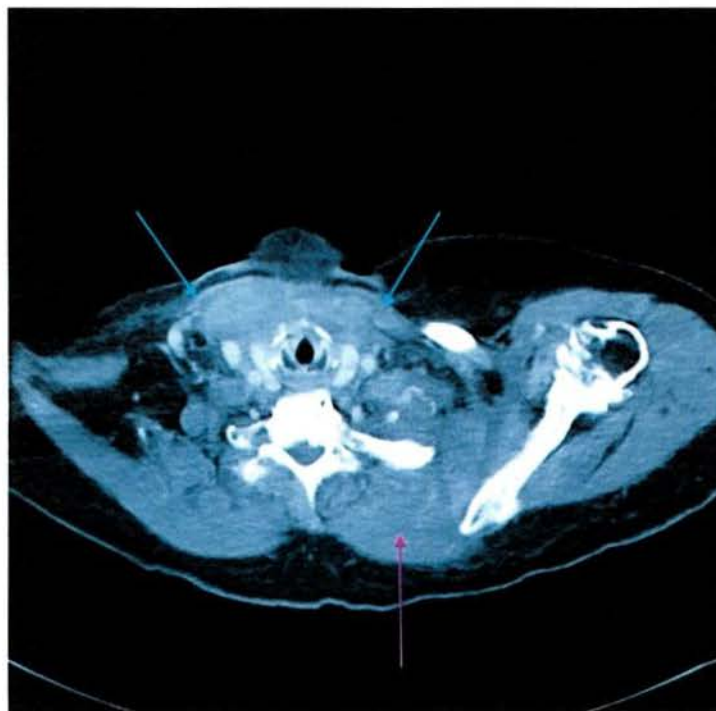

**Figure 1:** Significant thickening of the sternocleidomastoid muscles (blue arrows). Soft tissue density obliterating numerous fat planes extending into the mediastinum and completely encasing the major vessels and left paraspinal musculature including the left trapezius muscle (red arrow). The very few cases of breast cancer metastatic to the soft tissues predominantly describe focal or mass-like involvement. This diffuse, infiltrating appearance is highly unusual and most characteristic of severe infection/inflammation such as myositis or necrotizing fasciitis.

Erythrocyte sedimentation rate (ESR) was within normal limits at 26 mm/hr, and C-reactive protein (CRP) was undetectable. Lactate dehydrogenase (LDH) was within the labs reference range at 155 U/L, and aspartate



aminotransferase (AST) was normal at 26 U/L. Creatinine kinase (CK) was mildly elevated at 239 IU/L. Evaluation for an autoimmune etiology was negative, and the patient had no clinical improvement with high dose steroids.

A biopsy of the left sternocleidomastoid (SCM) was obtained which revealed infiltrating carcinoma. No associated inflammatory infiltrate or necrosis was identified. The tissue was strongly positive for estrogen receptor (ER), progesterone receptor (PR), pancytokeratin (Lu-5), high molecular weight cytokeratin (K903), GATA-3, and mammaglobin. Cells were mild to moderately positive for GCDFP-15 and E-cadherin, and negative for HER-2/neu, S-100, TTF-1, CD34, CD30, and PAX-8 (Figure 2). Staining with mammaglobin showed strong positivity within malignant cells. These immunohistochemical findings were most consistent with a breast primary malignancy. Biopsies from vocal cord, arytenoid, epiglottis, and uvula biopsies demonstrated no malignant cells.



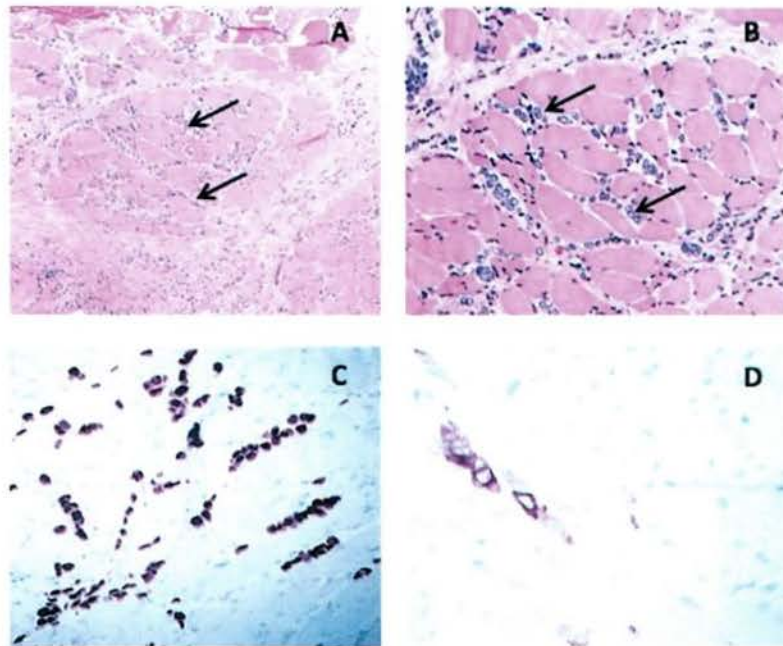

**Figure 2:** (A) Malignant cells (arrows) infiltrating through skeletal muscle and fibro-connective tissue (hematoxylin-eosin, original magnification X100). (B) A higher power view shows malignant cells infiltrating singly or in small clusters through muscle and fibro-connective tissue. No tubule formation is identified, which is typical of invasive lobular breast carcinoma (hematoxylin-eosin, original magnification X200). (C) Malignant cells alone and in single file strongly immunoreactive for GATA-3, a luminal marker for breast epithelium (original magnification X200). (D) Malignant cells showing strong immunoreactivity for mammaglobin another marker specific for breast carcinoma (original magnification x400).

The patient had no palpable breast masses, and no axillary, supraclavicular, or cervical lymphadenopathy was clinically appreciable. A bilateral breast ultrasound showed a hypoechoic 1.7 x 1.0 x 1.5cm mass in the left breast with increased vascularity highly suggestive of malignancy (BI-RADS 5) and a 1.1 x 1.1 x 0.5cm mass in the right breast without increased vascularity also suspicious for malignancy (BI-RADS 4). There were no pathologic axillary lymph nodes appreciated on imaging. Serum tumor markers were remarkable for elevated CA 15-3 to 299 U/mL and CA 27.29 to 238 U/mL. CEA was elevated just above the reference range at 3.5 ng/L.

The diagnosis of metastatic breast cancer was discussed with the patient and her family. Given her critical illness and patient's desire for a less aggressive palliative approach, the patient elected for anti-estrogen therapy with Fulvestrant over a trial of single-agent chemotherapy. She also agreed to palliative tracheostomy and radiotherapy (XRT) to expedite ventilator weaning. She underwent the four fractions of palliative XRT at 370cGy for a total dose of 1480 cGy. She was successfully weaned off of ventilator support and transitioned to home hospice. The patient declined further treatment. She passed away approximately one month later after the definitive diagnosis of metastatic breast cancer was made.

### ***Discussion:***

Breast cancer most frequently metastasizes to bone (70%), lung (66%), and liver (61%) but may involve other organs [13]. Malignant airway obstruction is more commonly found in patients with advanced local lung cancer but may rarely result from metastasis from cancers of the thyroid, breast, colon, melanoma, or kidneys [14]. This case demonstrates a rare instance of metastases to the SCM muscles along with the unusual presentation of airway obstruction due to local skeletal muscle invasion manifesting as myositis.

The patient's myositis caused by infiltrating carcinoma presented in a manner distinct from dermatomyositis (DM) and polymyositis (PM), idiopathic inflammatory myopathies that typically present with proximal muscle weakness and muscle inflammation. The differential diagnoses for DM and PM are broad and includes, sarcoidosis, amyloidosis, drug-induced myositis, and other infectious, familial, and autoimmune etiologies. Treatment is usually with corticosteroids or immunosuppressive agents. Our patient did present with progressive dysphagia but had no other findings suggestive of proximal muscle weakness or cutaneous manifestations of DM. ESR, CRP, LDH, and AST, which are commonly elevated in DM and PM, were within normal

limits, and CK levels were only mildly elevated. Furthermore, she was treated with steroids but did not demonstrate a significant clinical response. Diagnostic tissue biopsy did not reveal characteristic inflammatory cell infiltration, necrotic and regenerating muscle fibers, or atrophic muscle fibers that are characteristic of an inflammatory myositis. Although her CT scan was suspicious for myositis, her presentation and clinical course were not specifically suggestive of DM or PM.

The distinction between PM and the patient's myositis bears examination because PM is strongly associated with cancer, to such an extent that cancer surveillance and various imaging are warranted in new diagnoses [15]. Although less common, there are reported cases of paraneoplastic DM related to breast cancer [16, 17]. DM and PM are thought to manifest as paraneoplastic syndromes when cancer cells overexpress myositis-specific antigens (MSA) that cause autoimmune damage to both muscle and cancer mediated by T-cells [18]. However, in this case, myositis did not occur as a paraneoplastic syndrome mediated by T-cells, rather direct invasion of metastatic carcinoma cells caused the inflammatory changes seen on the patient's imaging and biopsy.

The nature of this breast cancer metastasis was also unusual. Skeletal muscle metastases are rare in and of themselves, likely due to a hostile microenvironment created by muscle's pH, ability to remove lactic acid associated with angiogenesis, the activation of lymphocytes and NK cells in skeletal muscles, and mechanical tumor destruction from motion. It is thought that for these reasons, skeletal muscle metastases from breast cancer are uncommon. However, this pattern of metastasis has been described and is usually seen with disseminated, multi-organ involvement [19]. When skeletal muscle metastases do develop, they often present as isolated, painful soft tissue masses in the involved areas [19, 20]. Typically, these metastases are challenging to evaluate with CT alone due to isodensity with surrounding muscle. They may be more appropriately identified with MRI or FDG PET-CT and are often found to have round or oval shapes with well-defined margins [21, 22]. However, in this case, the metastases manifested as diffuse infiltration of cervical musculature without a discrete lump or mass. Breast cancer presenting with direct muscle invasion in an infiltrative pattern mimicking myositis has only been reported in one other case [12]. Due to its relatively rare occurrence, there currently is no consensus on the standard treatment for skeletal muscle metastases, and further studies are needed to determine the prognosis and proper diagnostic and therapeutic treatment [19].



Given that imaging studies for this patient depicted what appeared to be impressive inflammatory stranding the muscles of the neck, it is probable that subtler changes may have been detected earlier in the disease course prior to the development of respiratory failure. Earlier imaging in this case may have led to more timely intervention and prevention of this airway emergency. Various modalities to achieve airway patency are available. These options may include: emergent tracheostomy, laser therapy, contact electrocautery, argon plasma coagulation, cryotherapy, photodynamic therapy, brachytherapy, and airway stenting [23].

### ***Conclusion***

This case illustrates a unique presentation of metastatic breast cancer presenting as a muscle infiltration mimicking myositis and resulted in airway compromise. Initial imaging showed distortion of tissue planes which appeared inflammatory in etiology thus confounding the differential diagnosis. This patient's initial subacute presentation of cough and dyspnea were non-specific and would be unlikely to trigger a concern for breast cancer. However, close clinical follow-up and repeat imaging may have led to a more timely diagnosis thereby preventing the development of imminent respiratory failure. Earlier recognition may have allowed for the availability of wider array of palliative interventions to improve the patient's life expectancy and quality of life.

Unfortunately, this patient's clinical course was highly aggressive, and she ultimately required urgent intubation and subsequent tracheostomy. A high index of suspicion for neoplasm should be maintained when patients present with an indeterminate myositis. For patients with progressive dyspnea, dysphagia, and evidence of myositis by imaging, it is important to biopsy areas of involvement to evaluate for sarcoidosis, amyloidosis, drug-induced myositis, other infectious, familial, autoimmune, as well as neoplastic etiologies. A wide range of therapies are available to patients with airway compromise secondary to malignancy but should coincide with goals of care.

**Disclosure:** The views expressed are those of the authors and do not reflect the official views or policy of the Department of Defense or its Components



## References:

1. Iqbal J, Ginsburg O, Rochon PA, Sun P, Narod SA. Differences in breast cancer stage at diagnosis and cancer-specific survival by race and ethnicity in the united states. *JAMA*. 2015;313(2):165-173.
2. Leong SP, Cady B, Jablons DM, et al. Clinical patterns of metastasis. *Cancer Metastasis Rev*. 2006;25(2):221-232.
3. Kreisman H, Wolkove N, Finkelstein HS, Cohen C, Margolese R, Frank H. Breast cancer and thoracic metastases: review of 119 patients. *Thorax*. 1983;38(3):175-179.
4. Ogiya A, Takahashi K, Sato M, et al. Metastatic breast carcinoma of the abdominal wall muscle: a case report. *Breast Cancer*. 2015;22(2):206-209.
5. Surov A, Machens A, Holzhausen HJ, Spielmann RP, Dralle H. Radiological features of metastases to the thyroid. *Acta Radiol*. 2016;57(4):444-450.
6. Lacka K, Breborowicz D, Uliasz A, Teresiak M. Thyroid metastases from a breast cancer diagnosed by fine-needle aspiration biopsy. Case report and overview of the literature. *Exp Oncol*. 2012;34(2):1
7. Rao MY, Wu JB. Invasive ductal breast cancer with extensive subcutaneous metastases in trunk: a case report. *Eur Rev Med Pharmacol Sci*. 2015;19(21):4101-4104.
8. Agrawal S, Jayant K, Agarwal RK, Dayama KG, Arora S. An unusual case of metastatic male breast cancer to the nasopharynx-review of literature. *Annals of palliative medicine*. 2015;4(4):233-238.
9. Tiwari V, Pande SC, Verma K, Goel S. Paranasal sinus and retro-orbital metastasis in a case of breast carcinoma: a clinicoradiological review. *BMJ Case Rep*. 2014;2014.
10. Davey S, Baer S. A rare case of breast cancer metastasising to the nasopharynx and paranasal sinuses. *Int J Surg Case Rep*. 2012;3(9):460-462.
11. Bayon R, Banas SK, Wenig BL. Case report: Metastatic breast cancer presenting as a hypopharyngeal mass. *Ear Nose Throat J*. 2013;92(3):E5-6.
12. Noda S, Kashiwagi S, Kawajiri H, Takashima T, Onoda N, Hirakawa K. [A case of metastatic breast carcinoma of the cervical muscles]. *Gan To Kagaku Ryoho*. 2013;40(12):2405-2407.
13. Leong SP, Cady B, Jablons DM, et al. Clinical patterns of metastasis. *Cancer Metastasis Rev*. 2006;25(2):221-232.

14. Murgu SD, Egressy K, Laxmanan B, Doblare G, Ortiz-Comino R, Hogarth DK. Central Airway Obstruction: Benign Strictures, Tracheobronchomalacia, and Malignancy-related Obstruction. *Chest*. 2016;150(2):426-441.
15. Fang, Yao-Fan, et al. "Malignancy in dermatomyositis and polymyositis: analysis of 192 patients." *Clinical rheumatology* 35.8 (2016): 1977-1984.
16. Sakai, Takehiro, et al. "Metachronous bilateral primary breast cancer associated with dermatomyositis." *The breast journal* 11.3 (2005): 225-226.
17. Merali, N., et al. "Paraneoplastic polymyositis presenting as a clinically occult breast cancer." *The Annals of The Royal College of Surgeons of England* 0 (2016): e1-e4.
18. Levine SM. Cancer and myositis: new insights into an old association. *Current Opinion in Rheumatology* 2006; 18(6):620-624.
19. Kim YW, Seo KJ, Lee SL, et al. Skeletal muscle metastases from breast cancer: two case reports. *J Breast Cancer*. 2013;16(1):117-121.
20. Ogiya A, Takahashi K, Sato M, et al. Metastatic breast carcinoma of the abdominal wall muscle: a case report. *Breast Cancer*. 2015;22(2):206-209.
21. Emmering J, Vogel WV, Stokkel MP. Intramuscular metastases on FDG PET-CT: a review of the literature. *Nuclear Medicine Communications* 2012;33(2):117-120.
22. Bello-Roufai D, Soares DG, Kerrou K, Khalil A, Richard S, Gligorov J, Lotz JP. Long-term complete reponse in a breast cancer patient with skeletal muscle metastases diagnosed using 18F-FDG-PET. *Oxford Medical Case Reports* 2017;2: 12-14.
23. Breitenbucher A, Chhajed PN, Brutsche MH, Mordasini C, Schilter D, Tamm M. Long-term follow-up and survival after Ultraflex stent insertion in the management of complex malignant airway stenoses. *Respiration*. 2008;75(4):443-449.